

Castleman's disease as cervical mass: a report of three cases and review of the literature

B. CAKABAY¹, S. AKBULUT¹, A. SEZGIN², I. GOMCELI¹, A.T. ARIKOK³, C. AKGUL OZMEN⁴, E. OZBEK⁵, M. KARGIN⁶

SUMMARY: Castleman's disease as cervical mass: a report of three cases and review of the literature.

B. CAKABAY, S. AKBULUT, A. SEZGIN, I. GOMCELI, A.T. ARIKOK, C. AKGUL OZMEN, E. OZBEK, M. KARGIN

Castleman disease is a rare disorder characterized by benign lymph node hyperplasia involving lymphatic tissue in the neck, mediastinum, abdomen and other areas. Disease was described for the first time in 1956 by Castleman. The etiopathogenesis of the disease is unknown. The disorder can be classified into three histopathological types: hyalin-vascular, plasma-cell and mixed.

We report three cases of the Castleman's disease (hyaline-vascular type) in three female patients with unilateral swelling of the neck. None of the patients developed any local or distant recurrence in postoperative follow-up.

RIASSUNTO: Malattia di Castleman come massa cervicale: tre casi e revisione della letteratura.

B. CAKABAY, S. AKBULUT, A. SEZGIN, I. GOMCELI, A.T. ARIKOK, C. AKGUL OZMEN, E. OZBEK, M. KARGIN

La malattia di Castleman, patologia rara descritta nel 1956 da Castleman, è caratterizzato da iperplasia benigna linfonodale di collo, mediastino, addome e altre regioni. L'etiopatogenesi della malattia è sconosciuta. Può essere classificata in tre istotipi: ialino-vascolare, plasmacellulare e misto.

Riportiamo tre casi di malattia di Castleman (tipo ialino-vascolare) in tre donne, manifestatasi con linfonodopatia cervicale unilaterale. Nessuno delle pazienti ha sviluppato recidiva locale o a distanza durante il followup postoperatorio.

KEY WORDS: Castleman's disease - Neck - Hyaline-vascular type.
Malattia di Castleman - Collo - Tipo ialino-vascolare.

Introduction

A number of terms were used to describe Castleman's disease, including angiofollicular or giant lymph node hyperplasia, since Castleman and colleagues described this entity in 1956 (1). Castleman et al. described this disease as 'hyaline vascular' type but, in contrast, in 1969 Flendrig et al. and later in 1972 Keller et al. recognised

a different histological type, which is now referred to as the 'plasma cell' type. But these two types were manifestations of the same disease because there were cases with overlapping histological features (2, 3).

This entity is currently classified into two major subgroups: localized Castleman's disease and multicentric (disseminated) Castleman's disease. There are also three histologic variants: hyaline-vascular, plasma cell and transitional (mixed type) in English literature (4, 5).

The localized form, identified by Benjamin Castleman, usually presents in young adults with localized masses in the mediastinum (60-75%), neck (20%) or less commonly intra-abdominal masses (10%). However multicentric Castleman's disease presents with polylmphadenopathy and frequently multi-organ involvement and is associated with systemic features. Multicentric Castleman's diseases are less common than the localized variant and while multicentric form follows a more aggressive natural course, systemic symptoms are rare in the localized form (6). The localized form is ty-

¹ Department of Surgery, Diyarbakir Education and Research Hospital, Diyarbakir, Turkey

² Department of Pathology, Diyarbakir Education and Research Hospital, Diyarbakir, Turkey

³ Department of Pathology, Diskapi Yildirim Beyazit Education and Research Hospital, Ankara, Turkey

⁴ Department of Radiology, Dicle University Faculty of Medicine, Diyarbakir, Turkey

⁵ Department of Infectious Diseases and Clinical Microbiology, Diyarbakir Education and Research Hospital, Diyarbakir, Turkey

⁶ Department of Pediatrics, President of Diyarbakir Education and Research Hospital

pically the hyaline-vascular type and most multicentric cases subsequently described have been of the plasma-cell type (7).

We report three patients with Castleman's disease arising in lymphoid tissue of the cervical region and underwent total excision.

Patients and methods

We present 3 cases of Castleman's disease localized in cervical region that were treated in Diyarbakir Education and Research Hospital between 2006-2009. Diagnosis were made by histopathological examination. HIV, HHV-8, EBV and HBV viral loads were studied by PCR method. Also IL-6 levels were measured by immunoassay method. The characteristics of three patients were showed in Table 1.

Case 1

A 17-year-old female was admitted to our hospital. She had suffered from neck swelling in the last one year. General physical examination revealed a mass, 3 cm of diameter, at posterior of the left sterno-cleido-mastoid muscle (SCM). Laboratory studies and chest radiography found no abnormalities. Computed tomography (CT) showed a mass, 41x20x25 mm in size, at posterolateral left SCM with irregular borders (Fig. 1). The tumor was resected completely. In the postoperative follow-up no local progression or recurrence or other problems were observed.

Case 2

A 27-year-old female patient presented with a 7-month history of supraclavicular mass. Physical examination revealed no significant abnormality except a firm, movable and non-tender mass measuring 3x4 cm in size, at posterior of the right SCM muscle. CT revealed a well-defined mass (3.2x4.3x5.2 cm) at the posterior of the right SCM muscle. Laboratory data and tumor markers were within the normal limits. Chest X-ray was normal. Extensive resection was performed. The mass was well capsulated and easily removed. There has been no evidence of progression or recurrence after 18 months of follow-up.

Case 3

A 23-year-old female patient was admitted to emergency unit with complaint of painful right cervical mass for last 7-8 months.

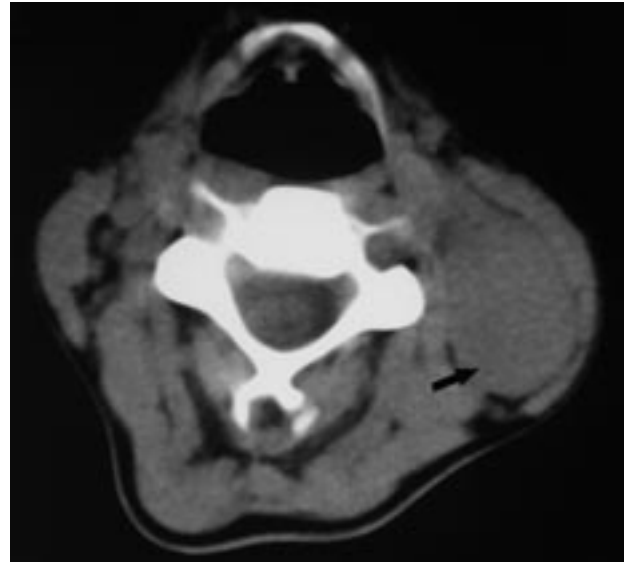

Fig. 1 - The follicle consist of large, concentrically arranged mantle zone lymphocytes surrounding atrophic germinal centers. The interfollicular areas contain a network of small vessels (hematoxylin and eosin, 200x magnification).

Examination revealed a mass on the left SCM. CT imaging of the neck showed a mass measuring 3.5x4.2x4 cm in diameter, which was located behind left SCM. There were no specific deviations in the biochemical results. Resection was performed. There was no local recurrence in postoperative follow-up.

Pathology

Histopathological examination of the surgical specimens revealed lymphoid mantles with germinal centers of varying sizes. These germinal centers were penetrated by hyalinised venules. Also the follicles were separated by hypervascular interfollicular tissue. High power demonstrated that the single follicle was composed entirely of concentrically arranged small lymphocytes penetrated by a number of small vessels. These histological findings are consistent with a diagnosis of Castleman's disease hyaline-vascular type (Fig. 2).

TABLE 1 - CHARACTERISTICS OF PATIENTS WITH CASTLEMAN'S DISEASE.

	Case 1	Case 2	Case 3
Age, yrs	17	27	23
Sex(M/F)	F	F	F
Onset	12 months	7 months	8 months
IL-6 level (pg/ml)	19,4	10,3	4,1
EBV viral load	Neg	Neg	Neg
HHV-8 viral load	Neg	Neg	Neg
HBV viral load	Neg	Neg	Neg
HIV viral load	Neg	Neg	Neg
Pathological type	Hyaline-vascular	Hyaline-vascular	Hyaline-vascular

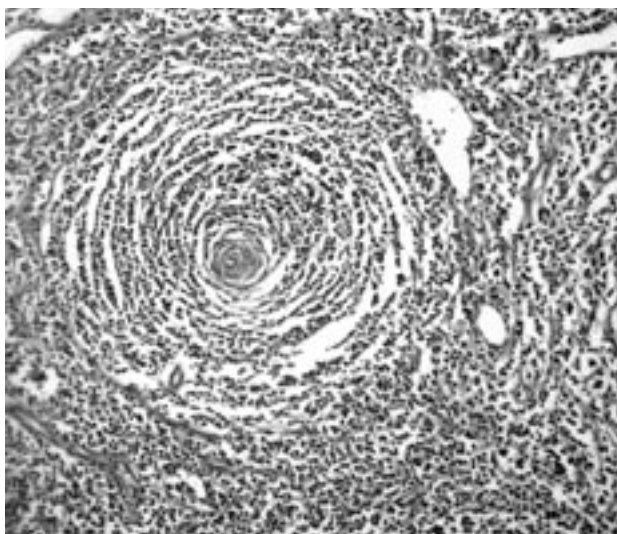

Fig. 2 - A left giant cervical mass of lymphoid tissue (41x20x25 mm) with irregular borders.

Discussion

Castleman's disease can be classified into three histopathological groups: hyaline-vascular type, with a good prognosis, plasma-cellular and mixed types; the latter two are both more aggressive than the hyaline-vascular type (8). All of our cases were of hyalin-vascular type and revealed very good prognosis.

Males and females are affected equally and the age is ranged from 8 to 66 years. Several immunological mechanisms have been proposed for the etiology including overproduction of interleukin-6 and human herpes virus type 8 infection (3, 9). The HHV-8, EBV, HBV and HIV viral loads were evaluated by PCR method. There were no abnormality in the results. In patients quantitative analysis were made by using IL-6 kit in Immulite-DPS® device by immunoassay method. Two of them showed elevated IL-6 levels (normal range <5 pg/ml) (10).

However there is no consensus on the underlying etiology of this entity but two main theories have been proposed. One theory submits that the disorder represents a reactive lymphoid hyperplasia initiated by chronic antigenic stimulation associated with a viral trigger (which remains undefined), most likely mediated through the respiratory or gastrointestinal tract, the most common affected sites. The other theory proposes that the masses are due to a developmental growth disturbance of the lymphoid tissue, i.e. a vascular lymphoid hamartoma (11).

Two clinical types of this disease have already been described, i.e. the localized or unifocal type and the multicentric or multifocal type. Traditionally the majority

of cases can be categorized as localized hyaline-vascular, localized plasma cell or multicentric plasma cell. The patients presented here were diagnosed as localized Castleman's disease of the hyaline-vascular type.

The localized hyaline-vascular type is often asymptomatic or, as in our patients, there are symptoms caused by the mass effect of the lesion. This type is seen in 90% of the cases of localized disease (12). This form may represent reactive lymphoid hyperplasia due to chronic antigenic stimulation from viral infection (13). The other 10 % of the cases of localized disease is defined as the localized plasma cell type. These patients present with symptoms such as fever, fatigue, weight loss and laboratory abnormalities.

The multicentric type is a systemic disease with disseminated lymphadenopathy, hepatosplenomegaly and other symptoms (14). This type is a more aggressive form with a potentially malignant profile in association, for example, with polyneuropathy, organomegaly, endocrinopathy, monoclonal proteinemia and skin lesions, Hodgkin's disease, Kaposi's sarcoma and acquired immunodeficiency syndrome (15).

The diagnosis of Castleman's disease is ultimately made by histology, thereby requiring either removal or biopsy of the lesion. Histological examination of the lymph node in the localized hyaline-vascular type shows small hyaline vascular follicles with interfollicular capillary proliferation. Histology of the affected lymph-nodes in the localized plasma cell type shows large follicles with intervening sheets of plasma cells. The multicentric type is histologically similar to the localized plasma cell type (14).

There are some benign and malignant conditions, including lymphoma and thymoma, which may appear histologically similar to Castleman's disease. Therefore, immunohistologic and immunologic gene rearrangement studies of the specimens can be useful in solidifying the diagnosis. Identifying an immunophenotypically varied population of B lymphocytes with polyclonal surface and cytoplasmic immunoglobulin markers helps to confirm the diagnosis of Castleman's disease and to differentiate it from lymphoma (11).

The most prominent sites are mediastinum (60-75%), neck (20%) or less commonly abdomen (10%) and axilla (4%). Reviewing the literature, we found only a few case reports of cervical Castleman's disease and most of them presented with a solitary neck mass (16-18). Only Song et al. reported a series of Castleman's disease that includes 12 patients (19).

The preoperative imaging of Castleman's disease is nonspecific. At CT scan, the lesions may present as a homogenous or heterogenous soft tissue mass, and contrast enhancement depends on the injection rate and volume of contrast media. The differential diagnosis must include infectious and inflammatory lesions such as

lymphadenitis, tuberculosis, sarcoidosis, toxoplasmosis, cytomegalovirus, mononucleosis, HIV and cat scratch disease (20).

The only diagnosis and curative treatment is the complete surgical excision of the mass and the surrounding nodes. All symptoms disappear after removal of the tumour. No recurrences have been reported in the literature after complete resection of the hyaline-vascular type. For patients who have incomplete or unresectable lesions, radiotherapy has been used with limited effectiveness. The unfortunate few case of the more aggressive plasma cell variant often require treatment with steroids and systemic chemotherapy.

References

1. Castleman B, Iverson L, Menendez VP. Localized mediastinal lymph node hyperplasia. *Cancer* 1956; 9: 822-830.
2. Flendrig JA, Schillings PM. Benign giant lymphoma: the clinical signs and symptoms. *Folia Medica Neerlandica* 1969; 12: 119-120.
3. Keller AR, Hochholzer L, Castleman B. Hyaline-vascular and plasma cell types of giant lymph node hyperplasia of the mediastinum and other localizations. *Cancer* 1972; 29: 670-683.
4. McCarthy MJ, Vukelja SJ, Banks PM, Weiss RB. Angiofollicular lymph node hyperplasia (Castleman's disease). *Cancer Treat Rev* 1995; 21: 291-310.
5. Dhingra H, Sondhi D, Fleischman J, Ayinla R, Chawla K, Rosner F. Castleman's disease and superior vena cava thrombi: a rare presentation and a review of the literature. *Mt Sinai J Med*. 2001; 68(6): 410-416.
6. A. Waterston M. Bower. Fifty years of multicentric Castleman's disease. *Acta Oncologica* 2004; 43(8): 698-704.
7. Frizzera G, Peterson BA, Bayrd ED, Goldman A. A systemic lymphoproliferative disorder with morphologic features of Castleman's disease: clinical findings and clinicopathologic correlations in 15 patients. *J Clin Oncol*. 1985; 3: 1202-1216.
8. Ridolfini MP, Rotondi F, Gourgiotis S, Alfieri S, Di Miceli D, Larocca LM, Doglietto GB. Retroperitoneal Castleman's disease. A report of two cases and analysis of the literature. *Chir Ital*. 2007; 59(1): 53-61.
9. Chronowski GM, Ha CS, Wilder RB, Cabanillas F, Manning J, Cox JD. Treatment of unicentric and multicentric Castleman disease and the role of radiotherapy. *Cancer* 2001; 92: 670-676.
10. G�rleyik G, C�rpici OZ, Aktekin A, Saglam A. The value of Ranson and APACHE II scoring systems, and serum levels of interleukin-6 and C-reactive protein in the early diagnosis of the severity of acute pancreatitis. *Ulus Travma Acil Cerrahi Derg*. 2004; 10(2): 83-88.
11. McCarty MJ, Svetislava JV, Banks PM. Angiofollicular lymph node hyperplasia (Castleman's disease). *Cancer Treat Rev*. 1995; 21: 291-310.
12. Frizzera G. Castleman's disease and related disorders. *Semin Diag Pathol*. 1988; 5: 346-364.
13. Gulati PG, Sun NC, Herman BK, Said JW, Cornford ME: Isolated leptomeningeal Castleman's disease with viral particles in the follicular dendritic cells. *Arch Pathol Lab Med*. 1998; 122: 1026-1029.
14. van der Berge M, Pauwels P, Jakimowicz J.J, Creemers G.J. Hyaline vascular Castleman's disease: a case report and brief review of the literature. *Neth J Med*. 2002; 60(11): 444-447.
15. Peterson BA, Frizzera G. Multicentric Castleman's disease. *Semin Oncol*. 1993; 20: 636-647.
16. Somdas MA, Ketenci I, Bicer S, Senturk M, Guney E. Castleman's disease as an unusual neck mass: case report. *Ann Otol Rhinol Laryngol*. 2004; 113: 459-461.
17. Beraldo S, Altavilla G, Bernante P, Pelizzo MR. Casteman's disease as an uncommon cause of a neck mass. *Acta Otolaryngol* 2006; 126: 108-111.
18. Chen CC, Jiang RS, Chou G, Wang CP. Castleman's disease of the neck. *J Chin Med Assoc*. 2007; 70: 556-558.
19. Song JJ, Jung MH, Woo JS, Chae SW, Hwang SJ, Lee HM. Castleman's disease of the head and neck. *Eur Arch Otorhinolaryngol*. 2006; 263: 160-163.
20. Ide C, De Coene B, Lawson G, Betsch C, Trigaux JP. Castleman's disease in the neck: MRI. *Neuroradiology*. 1997; 39: 520-522.

Authors contributions

Akbulut, Cakabay and Gomceli contributed writing the article and review of the literature as well as undertaking a comprehensive literature search; Kargin and Akbulut contributed design and manuscript preparation; Arıkok and Sezgin provided the histopathological information; Akg�l Ozmen provided the radiological information.

Competing interests

None of the authors listed in this manuscript disclose financial or other conflicts of interest.

Acknowledgements

This work was performed in Diyarbak�r Education and Research Hospital, Diyarbak�r, Turkey.